中文題目: 中秋烤肉蹲坐過久引發深度靜脈及肺栓篩之個

案報告

英文題目: Prolong squatting during Full-Moon

Festival BBQ induced deep vein thrombosis

and pulmonary embolism, a case report

作者: 王堯顯, 葉沐蒼

服務單位: 高雄市楠梓區健仁醫院醫療部

Abstract:

We present this case of thromboembolism caused by

prolong squatting. Our patient began to developed

left posterior knee pain after squatting for over two

hours on a Bar-B-Q session. Pulmonary embolism

was highly suspected and proved by CT san and

deep vein thrombosis by nuclear scan studies.

Case Report:

This 43-year old female patient with past history of ovarian cyst, and Carpal tunnel syndrome, she is not on hormonal therapy. She began to develop left posterior popliteal, calf pain after squatting for continuous two hour one week prior to admission. She was treated at local clinic intermittently without obvious improvement. She returned to the clinic again about half an hour prior to arrival at our emergency department. She was admitted to our intensive care unit due to shock status. Her initial CXR appears normal. EKG shows S wave at lead I, Q wave and T-inversion at lead III (Picture 1). After detail review of her history, we have began to suspect possible deep vein thrombosis and pulmonary embolism. Chest CT was arranged (Picture 2,3), where we have noted filling defects over bilateral main pulmonary arteries. Heparination has began, although her echocardiography were negative for embolism.

D-Diamer returned elevated at 908 (N<324).

Which prompted for perfusion, ventilation scan

(Picture 4), and radionuclide venography(Picture 5). Patient's condition has improved and was transferred out of ICU, with warfarin for anticoagulation. She remain stable on out-patient follow ups.

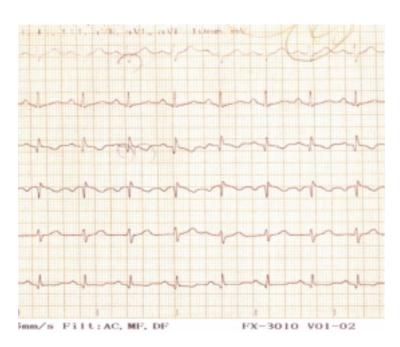

Picture 1, EKG: S1, Q3, and T3

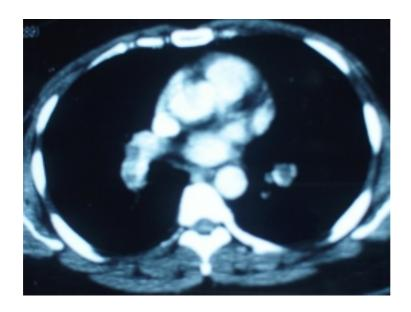

Picture 2, Chest CT: Filling defect over right pulmonary trunk

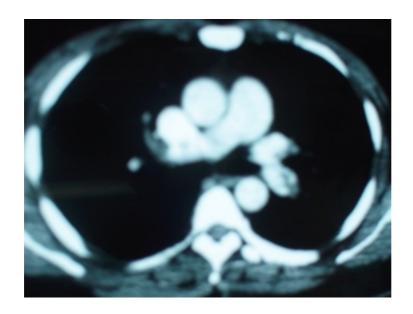

Picture 3, Chest CT: Filing defect over left pulmonary trunk

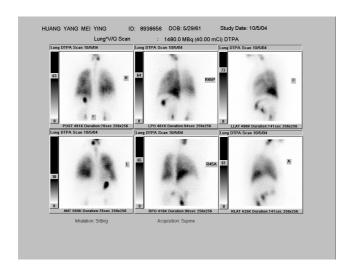

Picture 4, Perfusion, ventilation study,
perfusion defects in superior segment of right
lung and anterior basal, medial basal and
superior segments of left lung

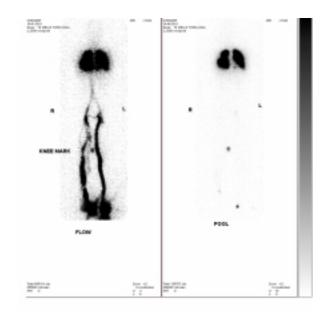

Picture 5, Radionuclide venography, bilateral DVT with obliteration of bilateral lower extremity and left iliac vein

## Discussion:

Thromboembolism is a multi-factorial disease resulting from the interaction between genetic and environmental risk factors. Pulmonary embolism triggered by the act of squatting are very rare. Squatting related venous thromboembolism has been reported on patients with underlying diseases such as atrial fibrillation, diabetics, hyper-coagulable states and etc.

Our patient was presented at our emergency department with syncope and hypotension. The prolong squatting may cause mechanical impairment of venous circulation. The initial thromemboli was formed at the leg, which further travels to the lung. Further treatment include life style modification; Frequent short walks, avoid oral contraceptives and alcohol, use elastic stockings, and continue anticoagulant therapy.